

Case Report

Ewing's Sarcoma of the Calcaneum

Abstract

Ewing's sarcoma of the calcaneum is rare. Radiological features of this tumor can be misinterpreted as other benign bone tumors due to its rarity. The overall prognosis of Ewing's sarcoma of calcaneum is inferior compared to other sites of this tumor. Hence, these tumors should have extensive radiological evaluation and histological confirmation as misdiagnosis and treatment delays will have detrimental outcomes.

Keywords: Calcaneum, ewing sarcoma, magnetic resonance imaging

Introduction

Ewing sarcoma is the second most common bone tumor occurring in children. It usually affects children of 5–20 years of age. This tumor occurring in the small bones of the hand and feet is rare. We report a case of Ewing's sarcoma of the calcaneum in a 10-year-old girl.

Case Report

A 10-year-old girl presented to an orthopedic center with pain and swelling of the left heel of 2 months duration. Physical examination revealed a firm immobile tender swelling in the left heel. Distal neurovascular status was normal. No significant medical history was noted.

Radiograph of the left heel showed an expansile lytic lesion in the calcaneum with cortical break and no periosteal reaction [Figure 1]. Magnetic resonance imaging (MRI) of the ankle revealed well-defined expansile cystic lesion in the calcaneum. The lesion appears predominantly isointense on T1-weighted imaging and heterogeneously hyperintense in T2-weighted imaging with septations and fluid layering [Figure 2]. There is a breach in the medial aspect with the extension of the lesion into the adjacent soft tissue with enhancement on postcontrast study. The radiologic impression was of aneurysmal bone cyst.

Curettage with bone grafting was performed at the orthopedic center. Histology of the lesion revealed highly cellular tumor

arranged in lobules with foci of cartilage and underlying bone trabeculae infiltrated by compact sheets of round cells with negligible cytoplasm and hyperchromatic nuclei with indistinct nucleoli. Osteoid production was not seen.

She was referred for further management to our center. A review of the slides confirmed a malignant round-cell tumor suggestive of Ewing's sarcoma. Immunohistochemistry showed diffuse strong membrane positivity to CD99 and negativity to the left coronary artery. Computed tomography (CT) of the chest, bone scan, and bone marrow examination excluded the presence of distant metastases. Diagnosis of nonmetastatic Ewing's sarcoma of the calcaneum was made.

After preoperative chemotherapy with alternating cycles of VDC (vincristine/doxorubicin/cyclophosphamide) and ifosfamide/etoposide (IE) for 12 weeks, she underwent below-knee amputation. Then she completed adjuvant chemotherapy with remaining cycles of VDC/IE chemotherapy and is presently on follow-up.

Discussion

Ewing's sarcoma is the second most common bone tumor occurring in children between the ages of 5 and 20 years. It affects the diaphysis of the long bones and is less commonly seen in flat bones and rarely in small bones of the arm and feet.^[1] The only prognostic features were tumour site and treatment according to study by casadei *et al.*^[2] Cook has reported 29 cases of Ewing's sarcoma of the calcaneum.^[3] They present

P Ajmal Sherif,
A Santa

Department of Medical
Oncology, Basavatarakam Indo
American Cancer Hospital and
Research Institute, Hyderabad,
Telangana, India

Address for correspondence:

Dr. P Ajmal Sherif,
Basavatarakam Indo American
Cancer Hospital and Research
Institute (Biachandri), Banjara
Hills, Road Number 10,
Hyderabad, Telangana, India.
E-mail: fashiitk@gmail.com

Access this article online

Website: www.ijmpo.org

DOI: 10.4103/ijmpo.ijmpo_50_16

Quick Response Code:



How to cite this article: Sherif PA, Santa A. Ewing's sarcoma of the calcaneum. Indian J Med Paediatr Oncol 2017;38:542-4.

This is an open access article distributed under the terms of the Creative Commons Attribution-NonCommercial-ShareAlike 3.0 License, which allows others to remix, tweak, and build upon the work non-commercially, as long as the author is credited and the new creations are licensed under the identical terms.

For reprints contact: reprints@medknow.com



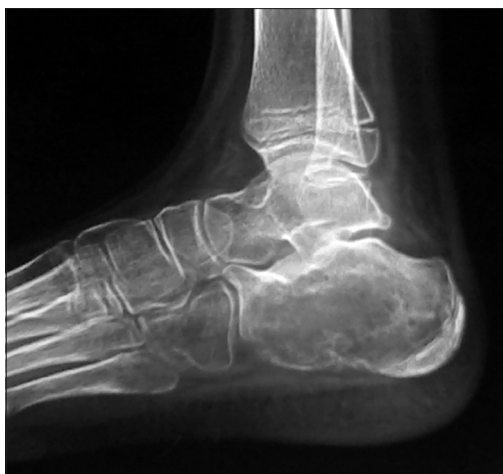

Figure 1: Radiograph showing well-defined expansile lytic lesion in the calcaneum

as swelling of the bone or soft tissue accompanied with pain and sometimes fever.

The radiographic features of Ewing's sarcoma include lytic, condensed lesion with permeative margins, cortical destruction, and aggressive periosteal reaction. There is generally an extraosseous soft-tissue component. However, in our patient, there was an expansile lytic lesion with no periosteal reaction or soft-tissue component, and an initial diagnosis of the aneurysmal bone cyst was made. Cystic changes with absence of cortical thickening and lamellated or speculated periosteal reaction are commonly seen in Ewing's sarcoma of the hand and feet.^[4] MRI can help in differentiating the tumor, but definitive diagnosis can be established only with biopsy. Skip metastases are commonly seen in the adjacent bones.^[5,6]

Even with clinical and radiological findings, Ewing's sarcoma can be misinterpreted as osteomyelitis, cartilaginous tumor, aneurysmal bone cysts, giant cell lesion, lymphoma, or osteosarcoma, and the distinction often requires extensive evaluation using varied imaging modalities.

The classical histology of Ewing's sarcoma is composed of sheets of small cells with high nuclear to cytoplasmic ratio. There are scant eosinophilic cytoplasm and round nuclei with finely dispersed chromatin and one or more tiny nucleoli. Immunohistochemistry plays an integral part in distinguishing these tumors from the other round cell tumors.^[7] The classic Ewing's sarcoma cells show membranous expression of CD99 and nuclear staining of FLI1, and as per the degree of neuroectodermal differentiation, there may be an expression of neuron specific enolase, synaptophysin, and S100 protein.^[8] Histologically, two patterns of presentation of Ewing's sarcoma of calcaneum –the diffuse and filigree type – have been described, with the diffuse pattern having better prognosis than the filigree pattern.^[10] The Ewing's family



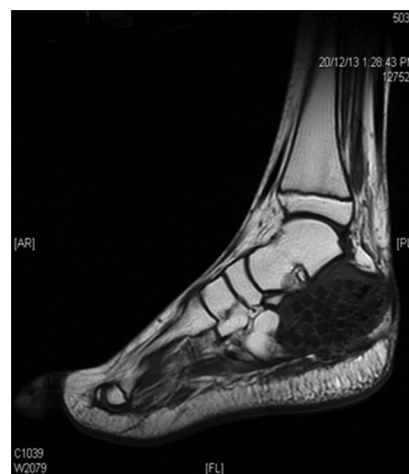

Figure 2: On T1-weighted imaging, the lesion was seen as low intensity with bone grafts

of tumors is associated with translocation t (11; 22) (q24; q12) in 85% of cases. Due to financial constraints, FLI1 and further genetic testing could not be done in our case.

Neoadjuvant chemotherapy followed by surgery is the mainstay of treatment. Radiation as a local form of treatment had worst outcomes in terms of morbidities and survival; hence, surgery is the best form of local therapy.^[9] Radiation is indicated if there is a residual tumor after surgical excision. Tumor necrosis after neoadjuvant chemotherapy is an independent prognostic marker.^[10] The survival rates of Ewing's sarcoma have improved with multimodality treatment. Prognostic factors influencing outcomes in Ewing's sarcoma are age, size, site, stage, and response to treatment. Extremity tumors have better prognosis compared to pelvic tumor and extraskelatal tumors. Ewing's sarcomas of the small bones of the hand and feet are rare and have poor outcomes, and among them, the calcaneal tumors have the worst prognosis.

Conclusions

Ewing's sarcoma of calcaneum is rare and has poor outcomes compared to tumors of other small bones. This case report reaffirms that the routine radiological management of Ewing's sarcoma should include radiography and MRI of the affected region, along with bone scan and CT of the chest. Histological confirmation is the mainstay of diagnosis and differentiates it from other benign pathologies. A multimodality approach is the mainstay of treatment. It is necessary to be aware of unusual locations of Ewing sarcoma for early diagnosis and better outcomes.

Financial support and sponsorship

Nil.

Conflicts of interest

There are no conflicts of interest.

References

1. Adkins CD, Kitaoka HB, Seidl RK, Pritchard DJ. Ewing's sarcoma of the foot. *Clin Orthop Relat Res* 1997;(343):173-82.
2. Casadei R, Magnani M, Biagini R, Mercuri M. Prognostic factors in Ewing's sarcoma of the foot. *Clin Orthop Relat Res* 2004;(420):230-8.
3. Cook MA, Manfredi OL. Ewing's sarcoma of the hand: A case report. *Bull Hosp Jt Dis* 1996;55:75-7.
4. Reinus WR, Gilula LA, Shirley SK, Askin FB, Siegal GP. Radiographic appearance of Ewing sarcoma of the hands and feet: Report from the intergroup Ewing sarcoma study. *AJR Am J Roentgenol* 1985;144:331-6.
5. Dahlin DC, Coventry MB, Scanlon PW. Ewing's sarcoma. A critical analysis of 165 cases. *J Bone Joint Surg Am* 1961;43-A:185-92.
6. Jalal H, Belhadj Z, Enneddam H, Madhar M, Fikry T, Essadki O, *et al.* Contribution of magnetic resonance imaging in the diagnosis of talus skip metastases of Ewing's sarcoma of the calcaneus in a child: A case report. *J Med Case Rep* 2011;5:451.
7. Shirley SK, Askin FB, Gilula LA, Vietti TJ, Thomas PR, Siegal GP, *et al.* Ewing's sarcoma in bones of the hands and feet: A clinicopathologic study and review of the literature. *J Clin Oncol* 1985;3:686-97.
8. Desai SS, Jambhekar NA. Pathology of Ewing's sarcoma/PNET: Current opinion and emerging concepts. *Indian J Orthop* 2010;44:363-8.
9. Escobedo EM, Bjorkengren AG, Moore SG. Ewing's sarcoma of the hand. *AJR Am J Roentgenol* 1992;159:101-2.
10. Picci P, Böhling T, Bacci G, Ferrari S, Sangiorgi L, Mercuri M, *et al.* Chemotherapy induced tumor necrosis as a prognostic factor in localized Ewing's sarcoma of the extremities. *J Clin Oncol* 1997;15:1553-9.